Left atrial appendage closure for atrial fibrillation in a patient with hypertrophic cardiomyopathy in whom long-term oral anticoagulation was not feasible

Mariusz Kłopotowski¹, Marek Konka², Marcin Demkow³, Krzysztof Kukula¹, Adam Witkowski¹

¹Department of Interventional Cardiology and Angiology, Institute of Cardiology, Warsaw, Poland

Adv Interv Cardiol 2019; 15, 3 (57): 380–381 DOI: https://doi.org/10.5114/aic.2019.87901

Atrial fibrillation (AF) is a frequent occurrence in patients with hypertrophic cardiomyopathy (HCM). These patients require anticoagulation for the prevention of thromboembolic complications irrespectively of their CHA₂DS₂-VASc score [1]. The European Society of Cardiology guidelines recommend the use of vitamin K antagonists as first line therapy for this indication, with new oral anticoagulants as an alternative choice [1]. There are, however, no recommendations for left atrial appendage (LAA) closure in this population, despite confirmed efficacy for primary and secondary stroke prevention in various non-valvular AF scenarios, where standard anticoagulation cannot be safely used [2, 3].

An 88-year-old woman with HCM had undergone successful alcohol septal ablation (left ventricular outflow tract gradient decreased from 130 mm Hg to 17 mm Hg after the procedure and 7 mm Hg at the recent follow-up) and pacemaker implantation in the past and had for some years suffered from paroxysmal AF.

At first she was treated with warfarin, but due to problems with attaining stable therapeutic international normalized ratio (INR) (repeatedly low to very high values) she was switched to a new oral anticoagulant – also withdrawn due to repeatedly occurring ocular hemorrhage. Her HAS-BLED score was 3, indicating high risk of bleeding. In effect, as anticoagulation did not seem a viable choice and the patient was unwilling to try another drug, a decision was made to close the LAA. The

left atrial diameter in the parasternal long axis view in transthoracic echo was 54 mm and LAA outlet dimensions on the transesophageal echo (TEE) were $2.3 \times 2.3 \times 10^{-2}$ 2.5 cm, the landing zone 2.0–2.1 cm and the LAA depth was 3.0-3.3 cm; there were no signs of thrombus. A trace of left to right shunt through patent foramen ovale was noted. Under general anesthesia and with TEE monitoring a 30 mm Watchman device was implanted and the LAA successfully closed (Figures 1 A, B). The patient was started on ASA 75 mg QD and clopidogrel 75 mg QD. A TEE examination at 42 days revealed a correctly positioned Watchman device, no leak and no thrombi (Figures 1 C, D). Clopidogrel was stopped and a decision was made to continue ASA indefinitely [4]. The tolerance of current therapy is good with no complications. During 3.5-year follow-up there were no thromboembolic complications and the patient remains clinically stable. Computed tomography one year after the procedure revealed a correctly thrombosed Watchman device with no leak. In conclusion, it seems that LAA closure may be a viable alternative to anticoagulation in HCM patients with poor drug tolerance. Any further conclusions require a larger study in this group of patients with high risk of thromboembolism due to AF episodes.

Conflict of interest

The authors declare no conflict of interest.

Corresponding author:

Mariusz Kłopotowski MD, Department of Interventional Cardiology and Angiology, Institute of Cardiology, 42 Alpejska St, 04-628 Warsaw, Poland, phone: +48 694 558 761, e-mail: mklopotowski@hotmail.com

Received: 21.03.2018, accepted: 21.01.2019

²Department of Congenital Heart Diseases, Institute of Cardiology, Warsaw, Poland

³Coronary and Structural Heart Diseases Department, Institute of Cardiology, Warsaw, Poland

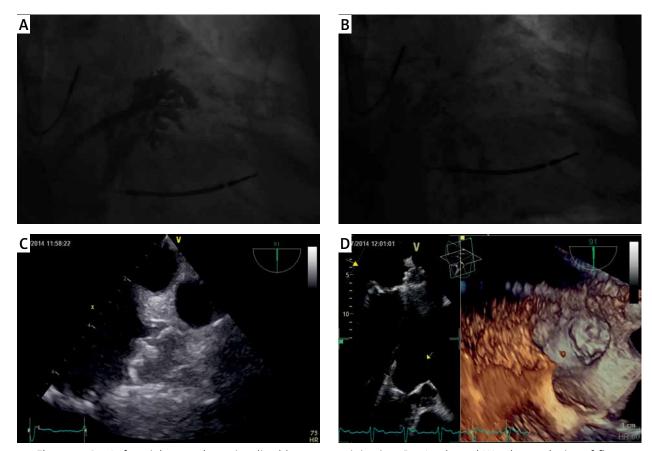

Figure 1. A – Left atrial appendage visualized by contrast injection. $\bf B$ – Implanted Watchman device of fluoroscopy. $\bf C$ – Transesophageal echocardiography image showing correctly positioned thrombosed Watchman device. $\bf D$ – 3D echo image showing a correctly occluded left atrial appendage

References

- Elliott PM, Anastasakis A, Borger MA, et al. 2014 ESC Guidelines on diagnosis and management of hypertrophic cardiomyopathy: the Task Force for the Diagnosis and Management of Hypertrophic Cardiomyopathy of the European Society of Cardiology (ESC). Eur Heart J 2014; 35: 2733-79.
- Grygier M, Olasinska-Wisniewska A, Araszkiewicz A, et al. The Watchman FLX – a new device for left atrial appendage occlusion – design, potential benefits and first clinical experience. Adv Interv Cardiol 2017; 13: 62-6.
- 3. Lasek-Bal A, Mizia-Stec K. Percutaneous closure of the left atrial appendage for secondary prevention of stroke in patients with atrial fibrillation and contraindications to chronic anticoagulant therapy. Postep Kardiol Interw 2015; 11: 14-8.
- 4. Pracon R, Demkow M. How to walk the tightrope between harm and protection in selecting the optimal antiplatelet treatment strategy after transcatheter left atrial appendage occlusion. Postep Kardiol Interw 2015; 11: 5-8.